

Radiology Images
Manal Niazi and M. Ashraf Farooq
Department of Radiology

X RAYS OF THE PELVIS SHOWING DIFFERENT PATHOLOGIES



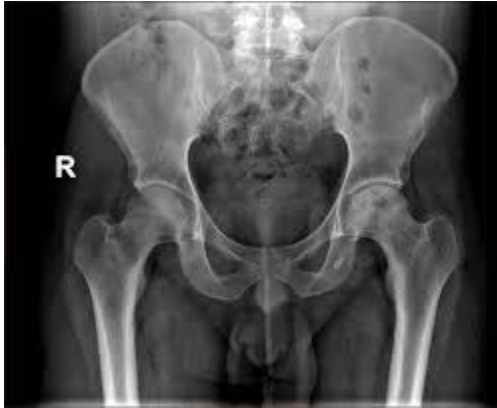

Image 1: Avascular Left Necrosis Hip



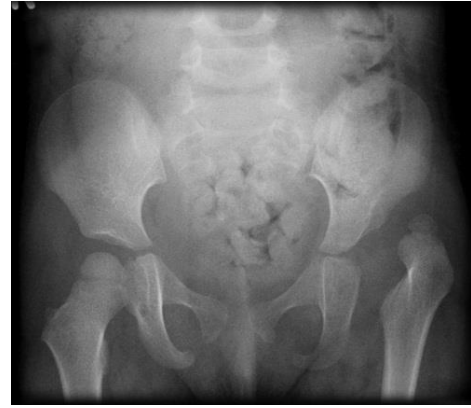

Image 2: Developmental Dysplasia Left Hip



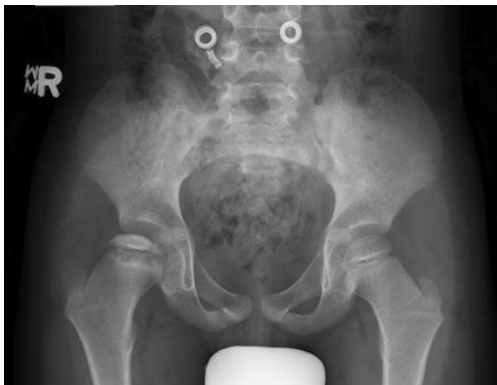

Image 3: Legg- Calve'- Pethes disease



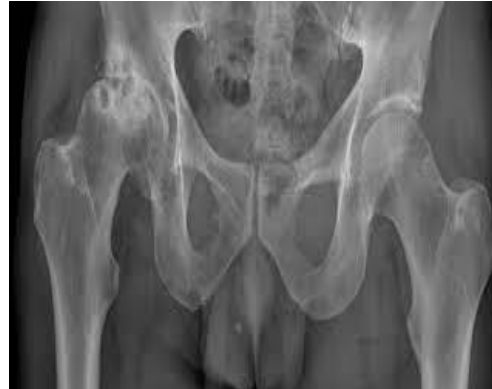

Image 4: Tuberculous Arthritis Right hip



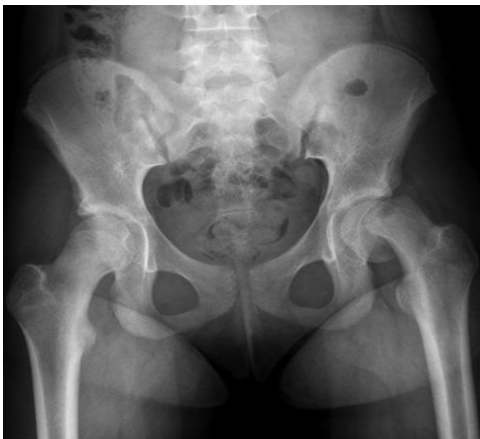

Image 5: Slipped Capital Femoral Epiphysis Left Hip



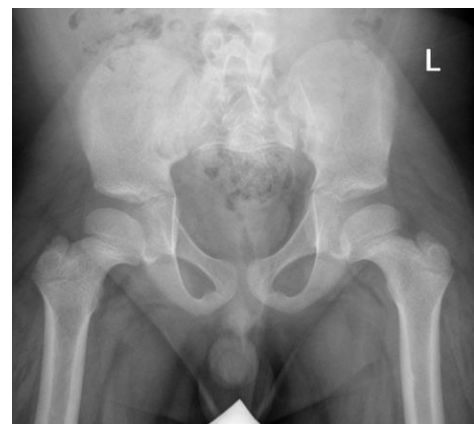

Image 6: Achondroplasia
(Square fattened iliac bones, Champagne glass pelvis, Horizontal acetabula)



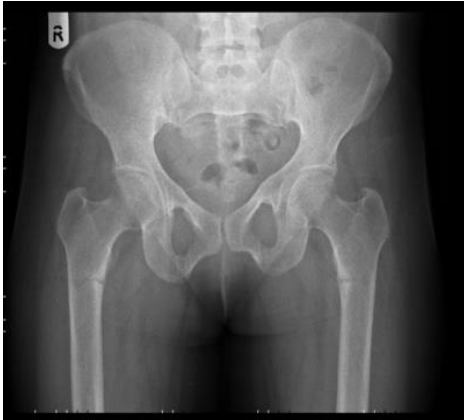

Image 7: Osteomalacia
(Looser's zones and deformed pelvis)



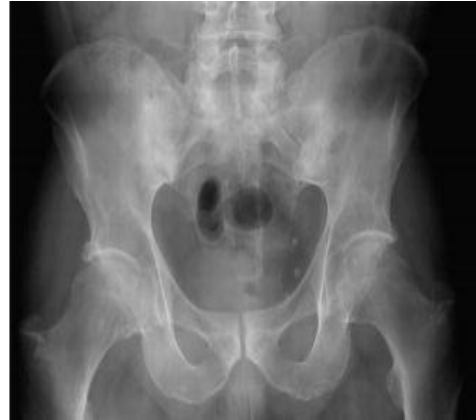

Image 8: Ankylosing Spondylitis
(Bilateral symmetrical sacroiliitis, Bilateral reduced hip joint space)



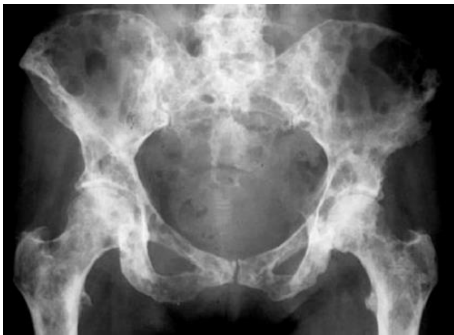

Image 9: Metastasis



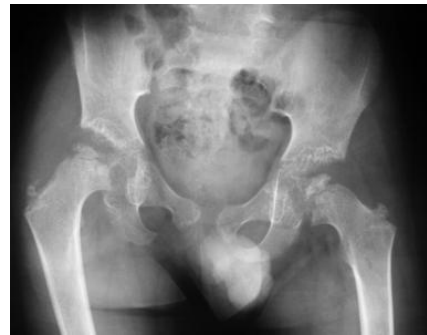

Image 10: Multiple Epiphyseal Dysplasia
(Irregular epiphysis)



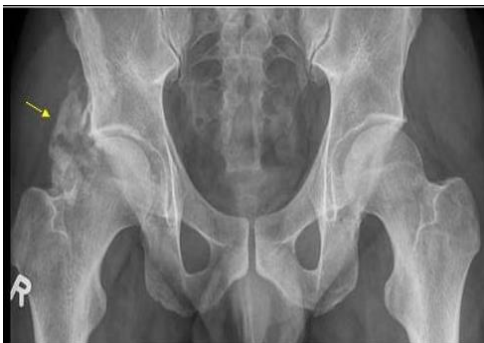

Image 11: Myositis Ossificans around Right Hip



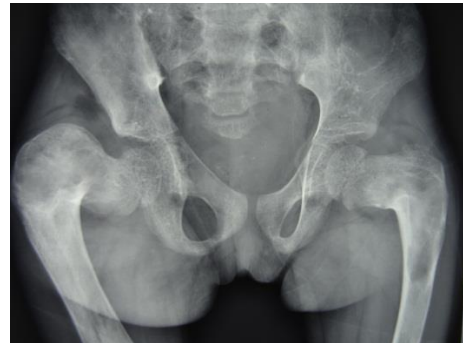

Image 12: Polyostotic Fibrous Dysplasia
(Shepherd's crook deformity)